Figure 1.
the electrode leads



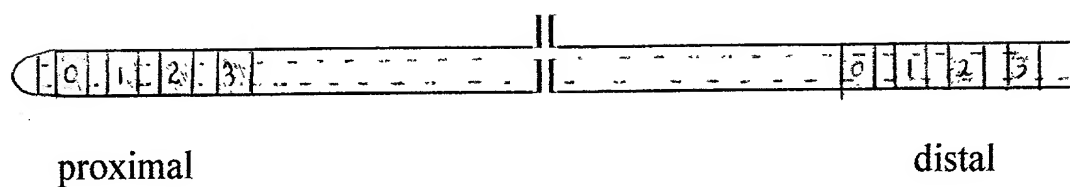

O.D. ~ 2 mm.

Figure 2.
neurovascular supply of the phallus
corpus cavernosum

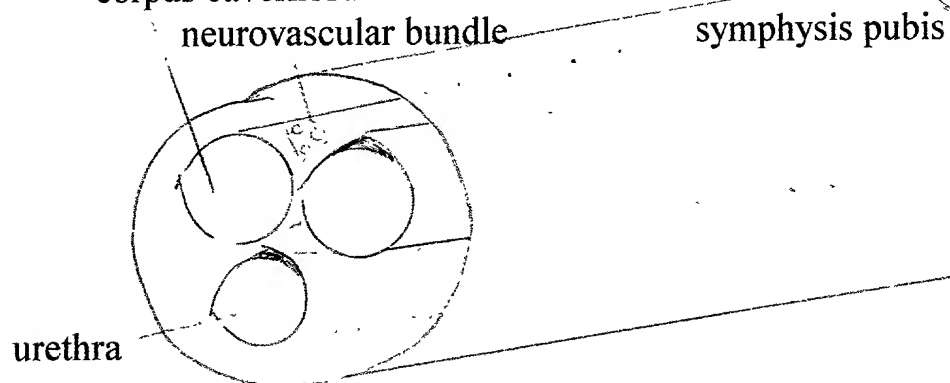

Figure 3.



circumferential, transcutaneous

Figure 4.

inventive device in surgical position

